Image-guided Minimally-invasive Cardiac Interventions

Terry Peters PhD



Biomedical Imaging Research Centre University of Western Ontario Imaging Research Labs - Robarts Research Institute





Surgical Cardiac Intervention

Cardiac Surgical Procedures

- Coronary Artery Bypass
- Valve repair/replacement
- Atrial-Septal Defect Repair
- Arrhythmia therapy
 - Surgery
 - Electrophysiological ablation

Conventional Approach

- Sternotomy
- Cardiopulmonary bypass
- Cardiac arrest

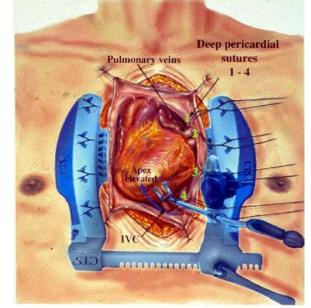





Sequelae of standard approach

- Lengthy healing times
- Increased risk of infection
- Systemic immune response
- Dislodged plaques
 - Neurological Stroke
 - Cardiac Heart attack

• "Surgery is a side-effect of therapy" Gérard M. Guiraudon MD



Minimally Invasive Cardiac Intervention

Motivation:

- Avoid sternotomy
- Avoid heart–lung machine
- Reduce recovery time
- Reduce costs
- Perform *therapy* on surface vessels or inside heart while avoiding (minimizing) *surgery*
- Validate therapy at time of procedure



MI Cardiac Procedures

- Electrophysiologically motivated
 - Map abnormal EP responses
 - Ablate tissue responsible for Atrial Fibrillation etc
 - Pacemaker lead placement for Cardiac Resynchronization Therapy
- Intracardiac Repair
 - Valves
 - Atrial Septal Defect
- Coronary Artery Bypass
 - Robotic Cardio-pulmonary Bypass Grafting (Da Vinci)



Minimally Invasive - Need Imaging

- Real-time intra-op Imaging (MRI, US, X-ray)
 - 2D or 3D imaging tracks instruments with respect to organ/target
- Pre-op imaging only (MRI-CT)
 - Register to patient
 - Navigate w.r.t. image model
 - Unfortunately targets move!
- Hybrid Intra-op US/MR/Xray Pre-op MRI/CT
 - US/MR tracks target and movement of organ
 - Tools represented virtually in image
 - Registered pre-op image provides global context
- Multi-model image fusion



Electrophysiological Cardiac Mapping

- Cardiac Map Spatial representation of cardiac electrophysiological (EP) activation
- Measured through:
 - Body Potentials
 - Epicardium
 - Endocardium

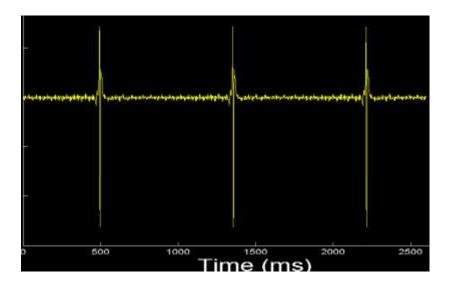

- Key tool in study of cardiac rhythm disorders (arrhythmias)
 - Nature of Arrhythmia
 - Location

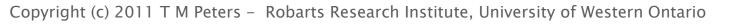



Atrial Fibrillation

- Atrial Fibrillation (AF) Cardiac arrhythmia causes rapid irregular heart beats
- Most common significant arrhythmia, affecting over 2.5 million people in North America
- Prevalence increases with age
- May lead to:
 - blood pooling (causing clots)
 - cardiac disease
 - stroke



Atrial Fibrillation

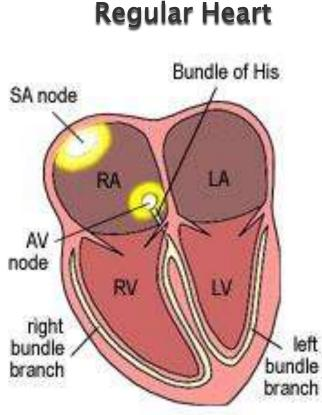

- RA Right Atrium
- LA Left Atrium
- **RV Right Ventricle**
- LV Left Ventricle
- SA Sinoatrial Node
- AV Atrioventricular Node

- Electrical impulses originate from SA node
- Travels
 simultaneously to LA
 and AV node
- Continues to RV and LV branches



Atrial Fibrillation

Bundle of His SA node RV LV right bundle branch

Regular Heart

Arrhythmatic Heart

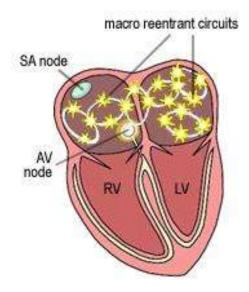

Images from "The Atrial Fibrillation Page" website Copyright (c) 2011 T M Peters – Robarts Research Institute, University of Western Ontario



- Study of Atrial Fibrillation:
 - Focal or Reentry?

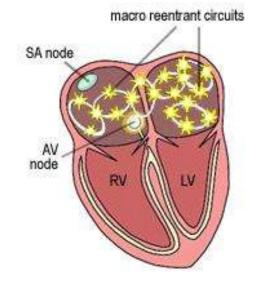



- Study of Atrial Fibrillation:
 - Focal or Reentry?
 - Single or Multiple Sources?

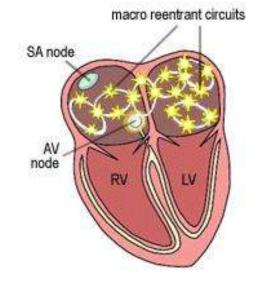



- Study of Atrial Fibrillation:
 - Focal or Reentry?
 - Single or Multiple Sources?
 - Myogenic or Neurogenic?

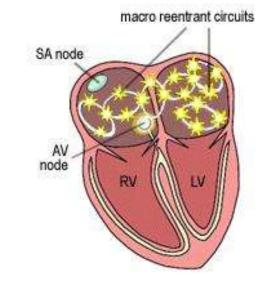



Study of Atrial Fibrillation:

- Focal or Reentry?
- Single or Multiple Sources?
- Myogenic or Neurogenic?
- Treating Atrial Fibrillation:
 - Medication

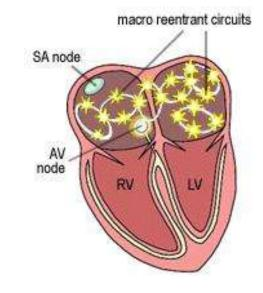



Study of Atrial Fibrillation:

- Focal or Reentry?
- Single or Multiple Sources?
- Neurogenic or Myogenic?
- Treating Atrial Fibrillation:
 - Medication
 - Catheter Ablation
 - Single region or electrical "fence"

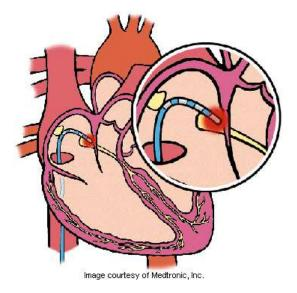



Cardiac Mapping/Ablation Systems

- Cardiac Map Spatial representation of cardiac electrophysiological (EP) activation
- Image-guidance system to create accurate cardiac maps and guide catheter ablation therapy
- Emerging technologies include:
 - Mapping/Ablation/US imaging Catheters
 - Monitoring
 - Tracking
 - Visualization



Contact Mapping

- CARTOTM XP EP Navigation System (Biosense-Webster)

 Point-based contact mapping
- Magnetic tracking with mapping/ablation catheter
- Reconstructs anatomy based on sampled locations
- Map samples to 3D CT
- RF or cryo ablation

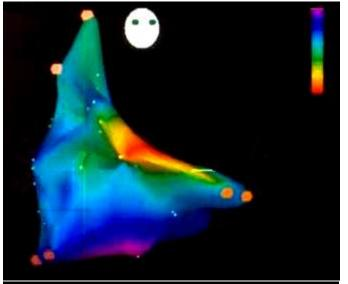

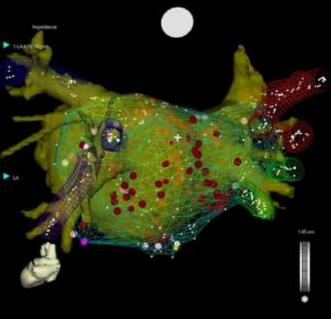

Non-Contact Mapping

- EnSite System (St Jude Medical)
- Multielectrode Array (MEA)
 - Records electrograms from blood pool
 - Interpolates back onto CT surface model
- Ablation catheter
 - Tracked by MEA/surface electrode patches
 - Perform Ablation (RF or Cryo)

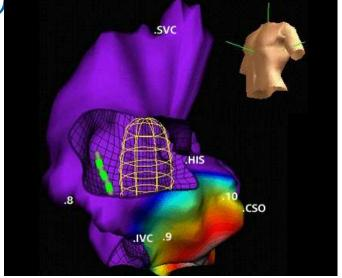





EP Ablaltion

- Identify abnormalities
- May EP responses on surface model
- Observe catheter model within 3D display
- Guide catheter to target
- Ablate target
- Monitor ECG signals to ensure effective ablation



Cardiac Mapping/Therapy Systems

Advantages:

- 3D visualization for studying cardiac arrhythmias
- Anatomy and Electrophysiology
- Image guidance for targeting and delivering therapy

• Limitations:

- Static representation of dynamic environment
- Cardiac map geometry seldom based on patient-specific data



Cardiac Resynchronization Therapy

White et al. JACC Cardiovascular Imaging 3:9. 2010

- Vascular-based interventions mitigated by scar in myocardium.
- Fuse 3D myocardial scar and coronary imaging
 - guide Coronary Resynchronization Therapy (CRT) or Coronary Artery Revascularization (CAR)
- Pre-procedural fused volumetric imaging of scar and vasculature
 - identify scar regions



Image fusion

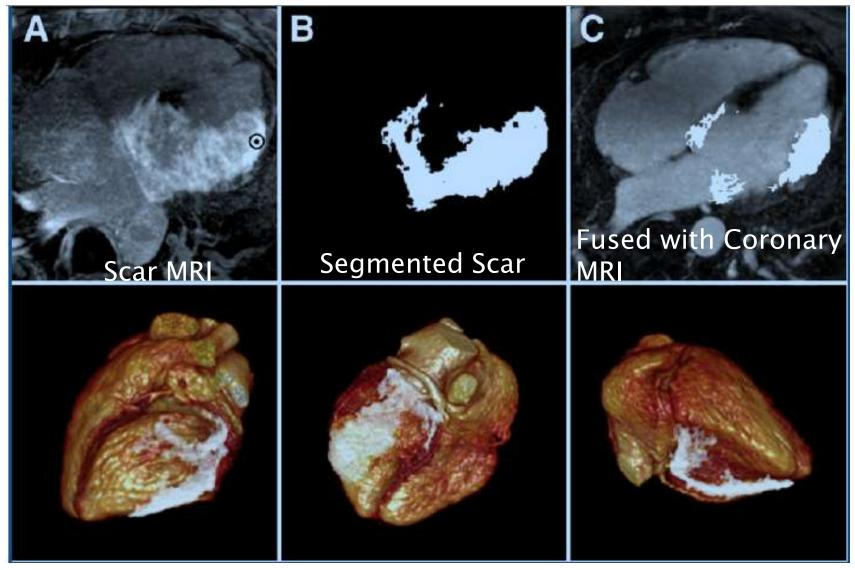

Volume Rendered Fused Views



Fused 3D coronary MRA/3D scar map (3T)

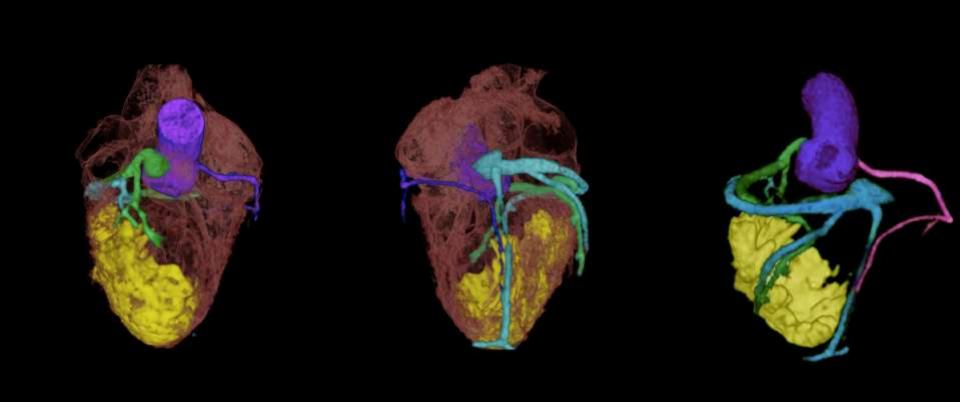

Patient with Ventricular Tachycardia



Lead Placement based on Image Guidance

3D coronary CT in patient undergoing CRT showing transmural calcified scar – leads directed distally under X-ray guidance.

Next step – fuse scar MR image with X-ray fluoro

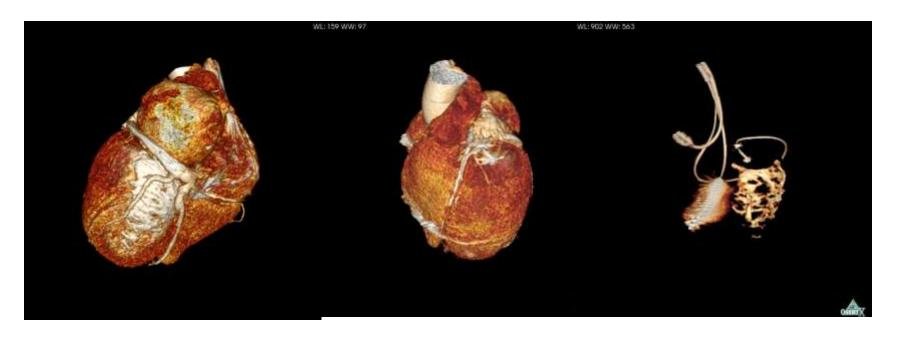



Intra-Cardiac Targets

- ASD; Mitral, Aortic Valves

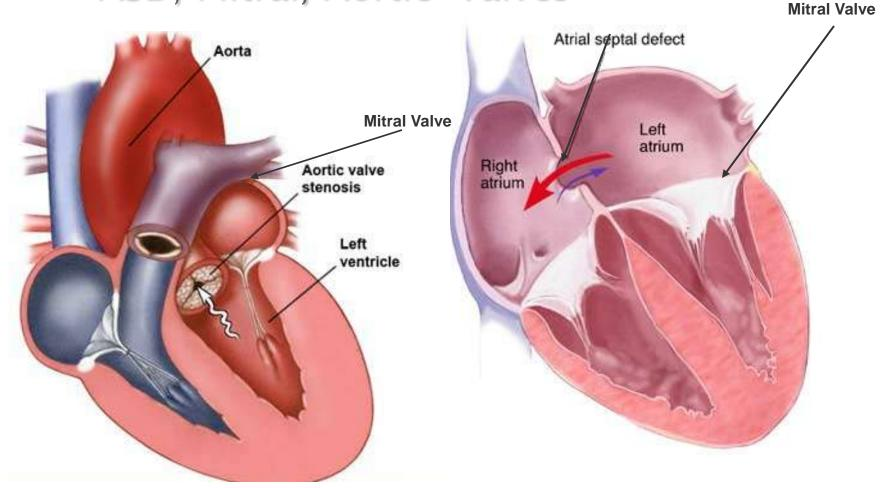



Minimally-invasive access

Trans catheter approach

- Introduce instrument/ device through vascular system
- Passive guidance -
 - manipulate catheter from distal end
- Active guidance -
 - "drag" catheter tip with magnetic field: "Stereotaxis"
- Stent-based device fixation
 - ASD
 - Aortic valve

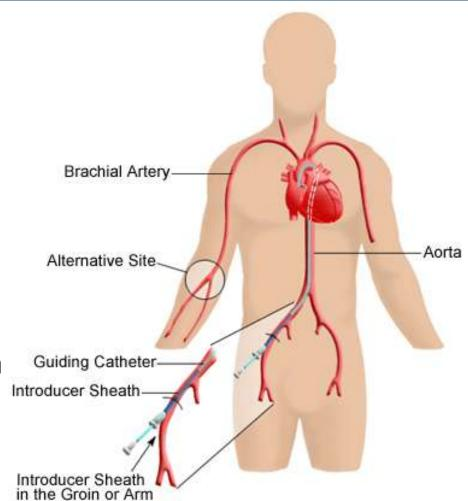



Minimally-invasive access

- Trans thoracic approach
 - Minithoracotomy
 - Introduce devices via
 - Apex
 - Atrial appendage

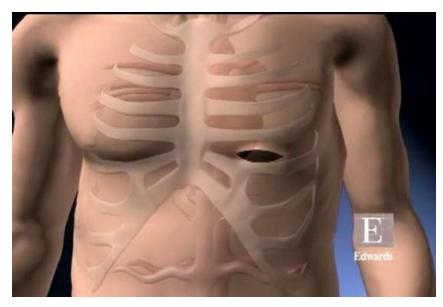

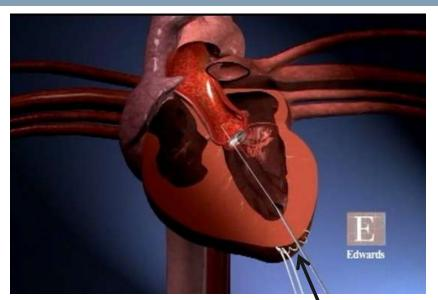

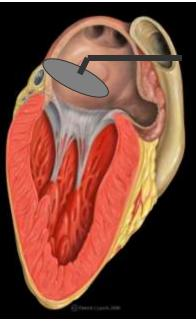

"Purse-string" suture



Guiraudon Universal Cardiac Introducer (GUCI)

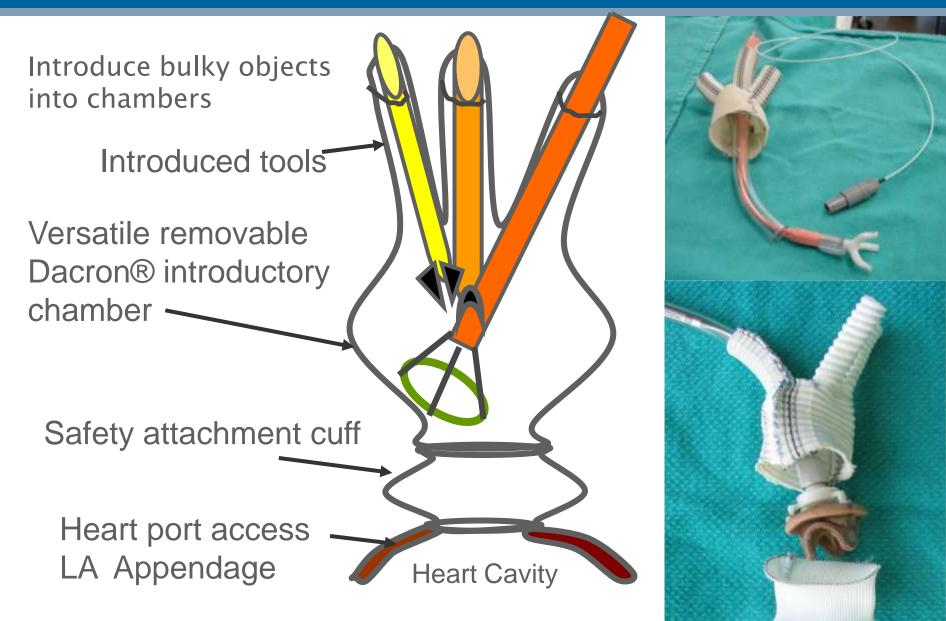

Applying GUCI to Left Atrial Appendage

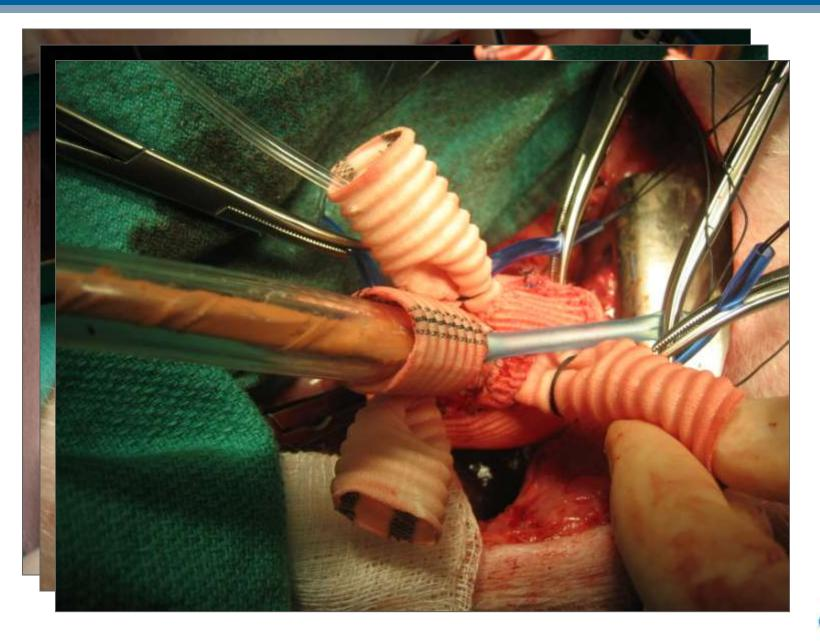



Without direct vision, need to know...

- Location of target
- Position of instrument with respect to target
- Orientation of instrument(s)
- Orientation of prosthesis
- Accuracy of prosthesis positioning



Fluoroscopy

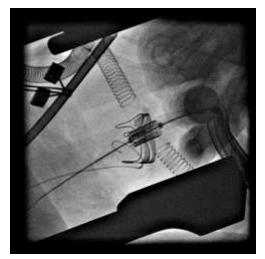

- Advantages
 - Real time
 - Present standard of care

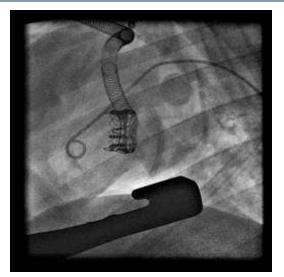

- Disadvantages
 - X-ray dose
 - Patient, staff
 - Cannot see target
 - 2D image only
 - Cannot visualize valve prosthesis with respect to annulus or coronary ostia.



Ultrasound (Echo)

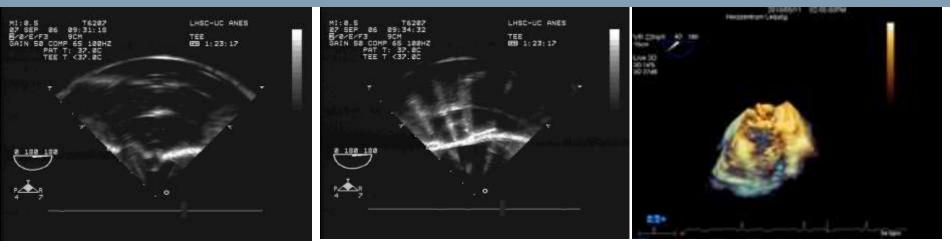

- Trans-esophogeal echo
 - Advantages:
 - Cost effective
 - Real-time
 - OR compatible

Limitations:

- Lack of context
- Poor perception
- Limited field-of-view
- Shading of view by instruments in field
- Limited availability of streaming 3D TEE



3D Transesophogeal Echo (TEE)

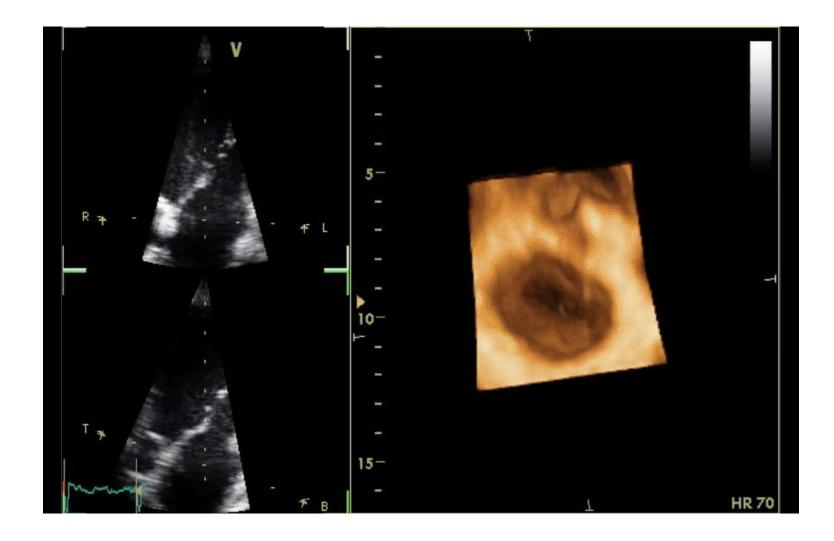



3D Transesophogeal Echo (TEE)





Multi-modal fusion for TAVI

Transcatheter Aortic-Valve Implantation

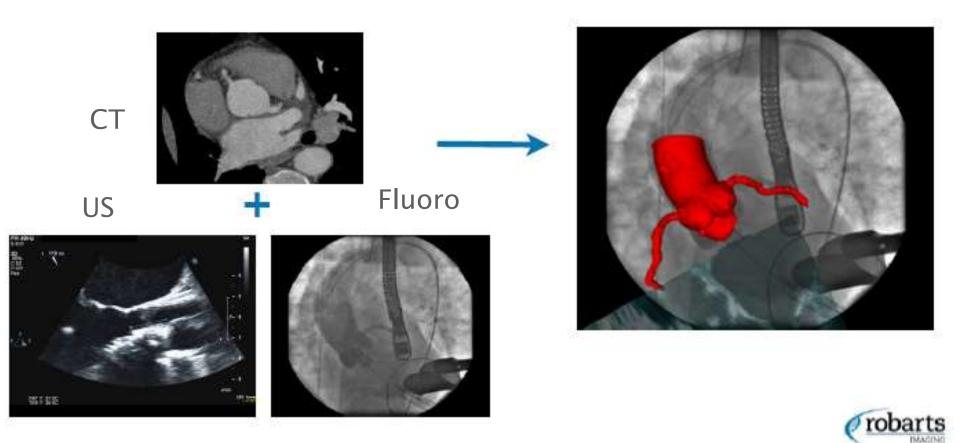

Transapical Beating-heart MV repair

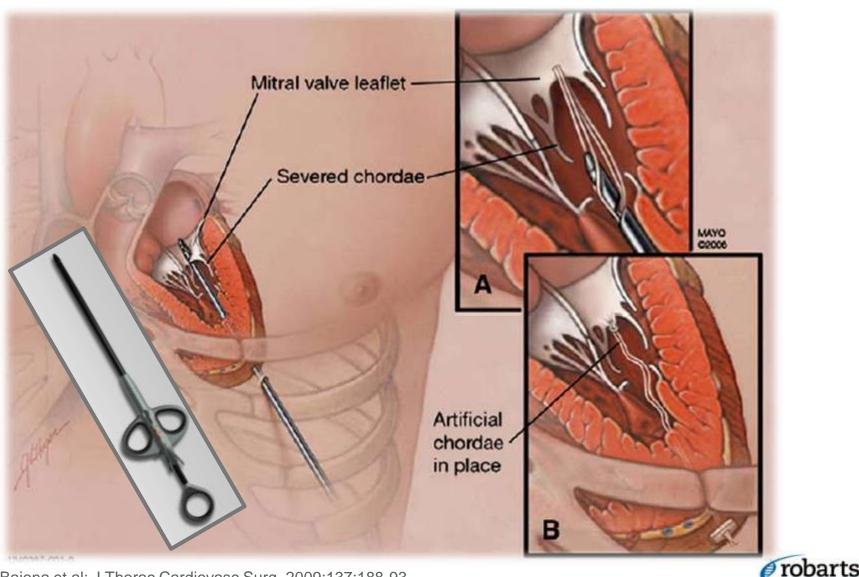

Bajona et al; J Thorac Cardiovasc Surg. 2009;137:188-93.

NeoChord procedure

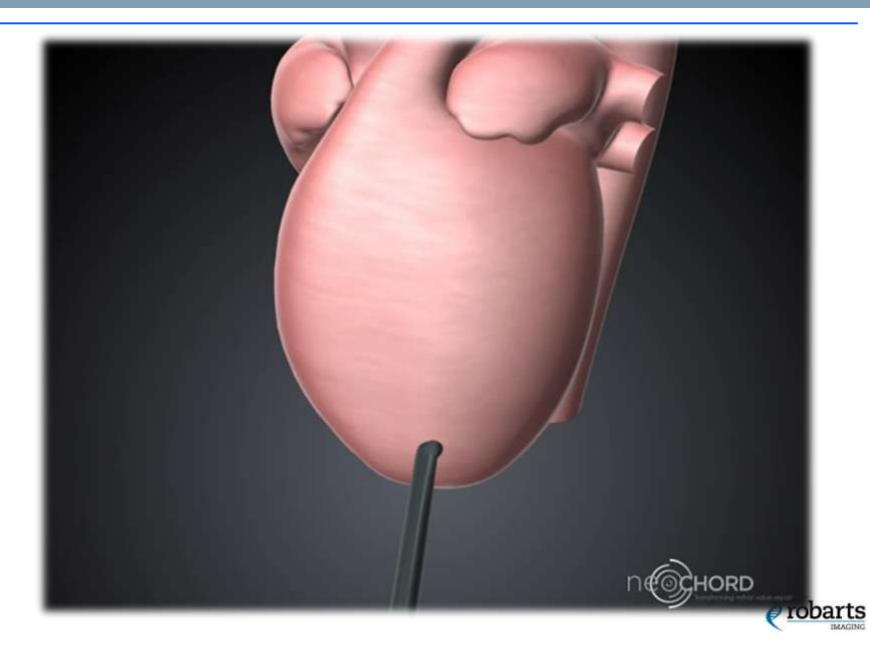

3D visualization

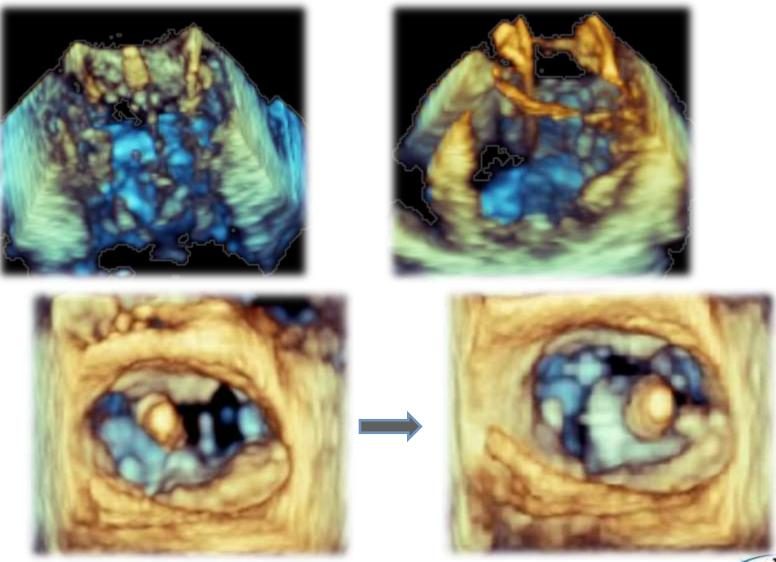

Michael Borger, Joerg Seeburger, Fred Mohr Heart Center Leipzig,



Limitations of US alone

- Limited field of view in real-time mode
- Poor resolution
- Lack of detail
- Difficult to accurately track position and orientation of tools
- Artefacts introduced by instruments in field



Tool Navigation: Image vs AR

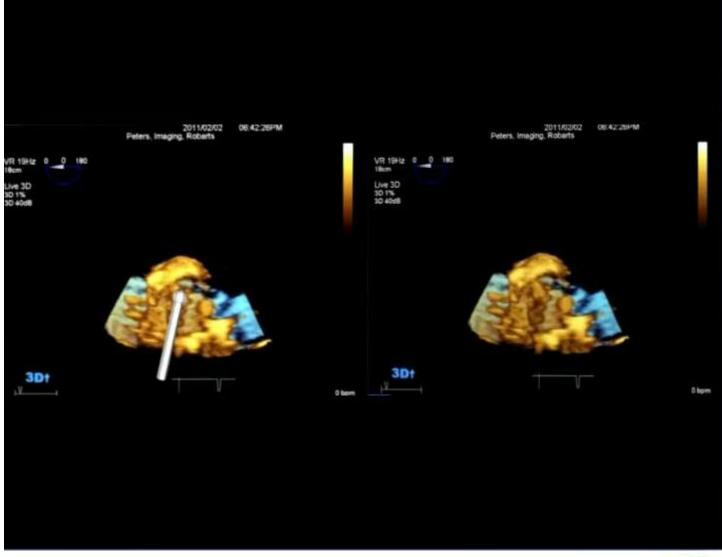



Solution...

- Register pre-operative image of environment to US to provide context
- Track instruments with magnetic tracking (e.g. NDI Aurora[™], Ascension Micro-bird[™])
- Generate virtual representations of tools
- Represent instruments, Pre-op images and US transducer in common coordinate system
- Display US image in Virtual Reality environment with tools and pre-op data



Tool Navigation & Fastening

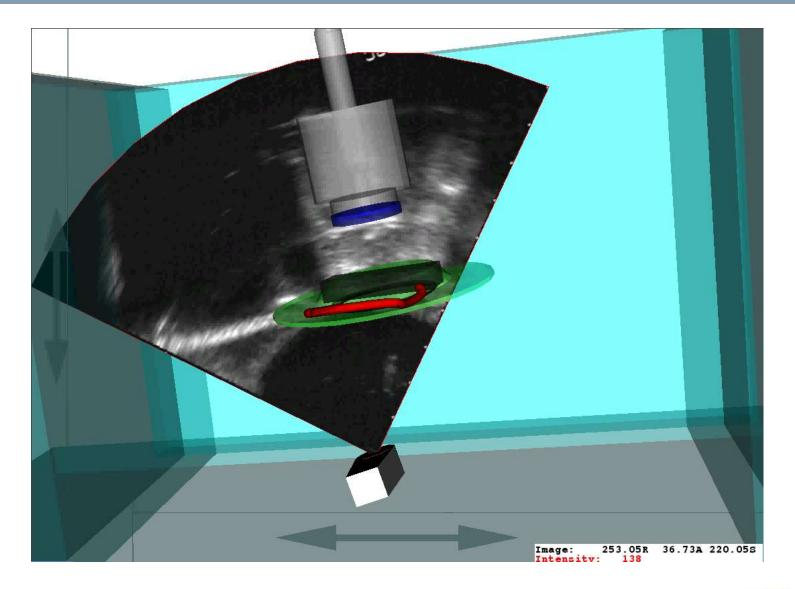



Linte et al., SPIE, 2007

Registering dynamic model

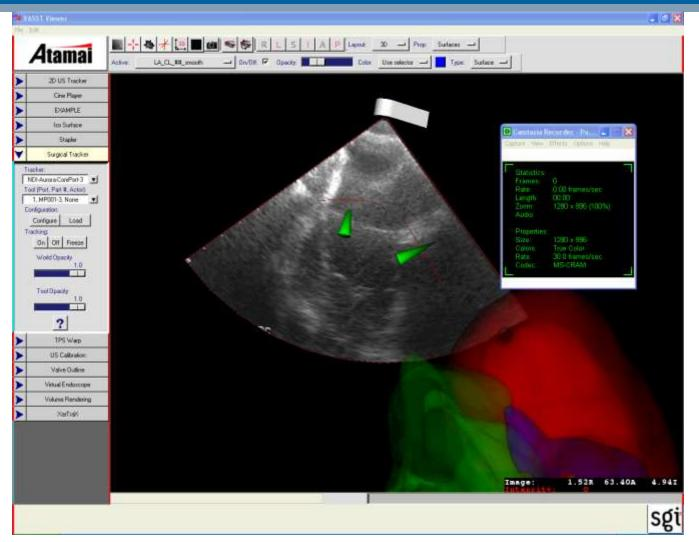



Guidance for ASD patch placement

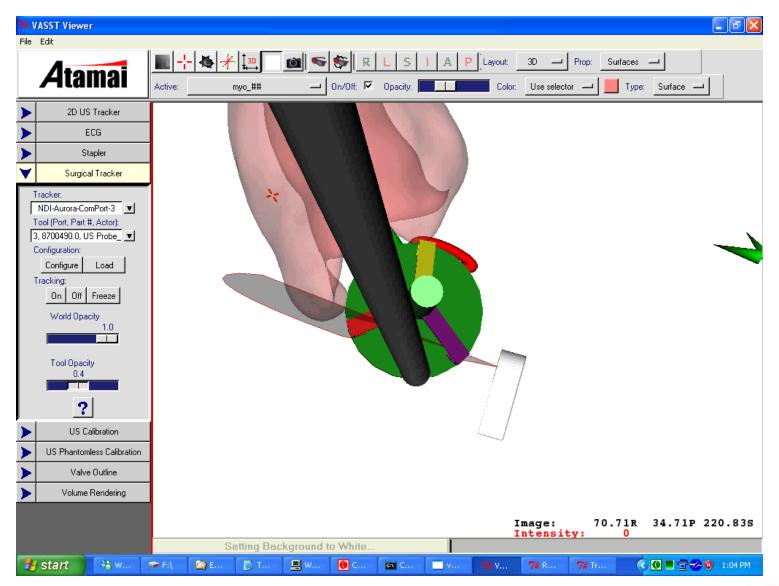



Future Directions and Challenges

- Robust integration of pre-operative imaging into therapy guidance will enable new procedures
- Ultrasound seems ideal candidate for bridging preop images with patient
- Pre-op imaging/US may eliminate need for intra-op X-ray
- Intra-cardiac beating heart procedures will depend on image-guidance
- Challenges
 - 3DUS image acquisition rate
 - Dynamic image registration
 - Deforming pre-op model during procedure
 - Image/Display latency
 - Information overload



